



Title: Method for Treating Autoimmune Diseases  
Inventor: Hirschman  
Application No. 09/316,624  
Attorney Docket No. 11530-018-999

1/7

### Spontaneous Pain

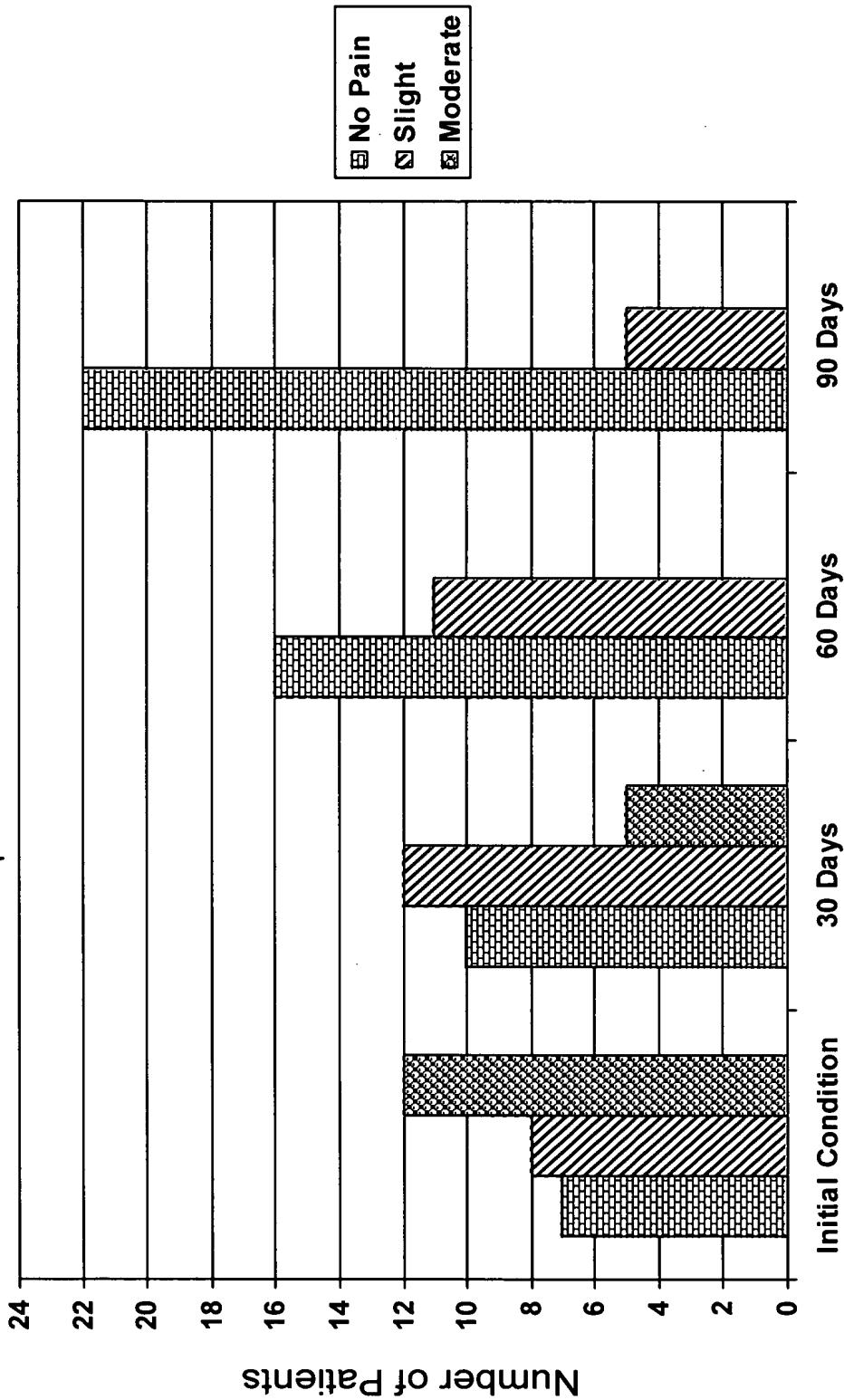

Fig. 1A

Title: Method for Treating Autoimmune Diseases  
Inventor: Hirschman  
Application No. 09/316,624  
Attorney Docket No. 11530-018-999

2/7

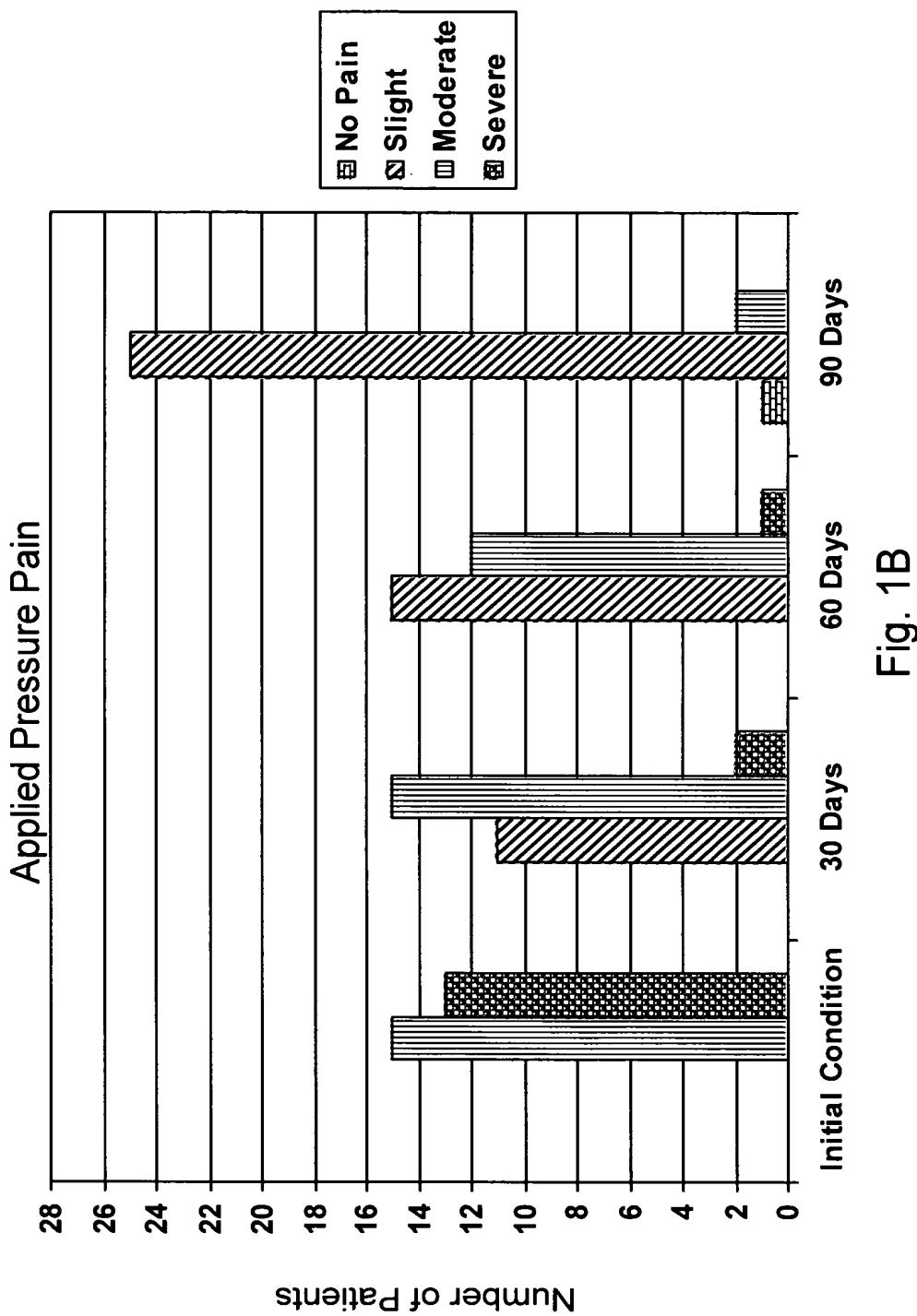

Fig. 1B

Title: Method for Treating Autoimmune Diseases  
Inventor: Hirschman  
Application No. 09/316,624  
Attorney Docket No. 11530-018-999

3/7

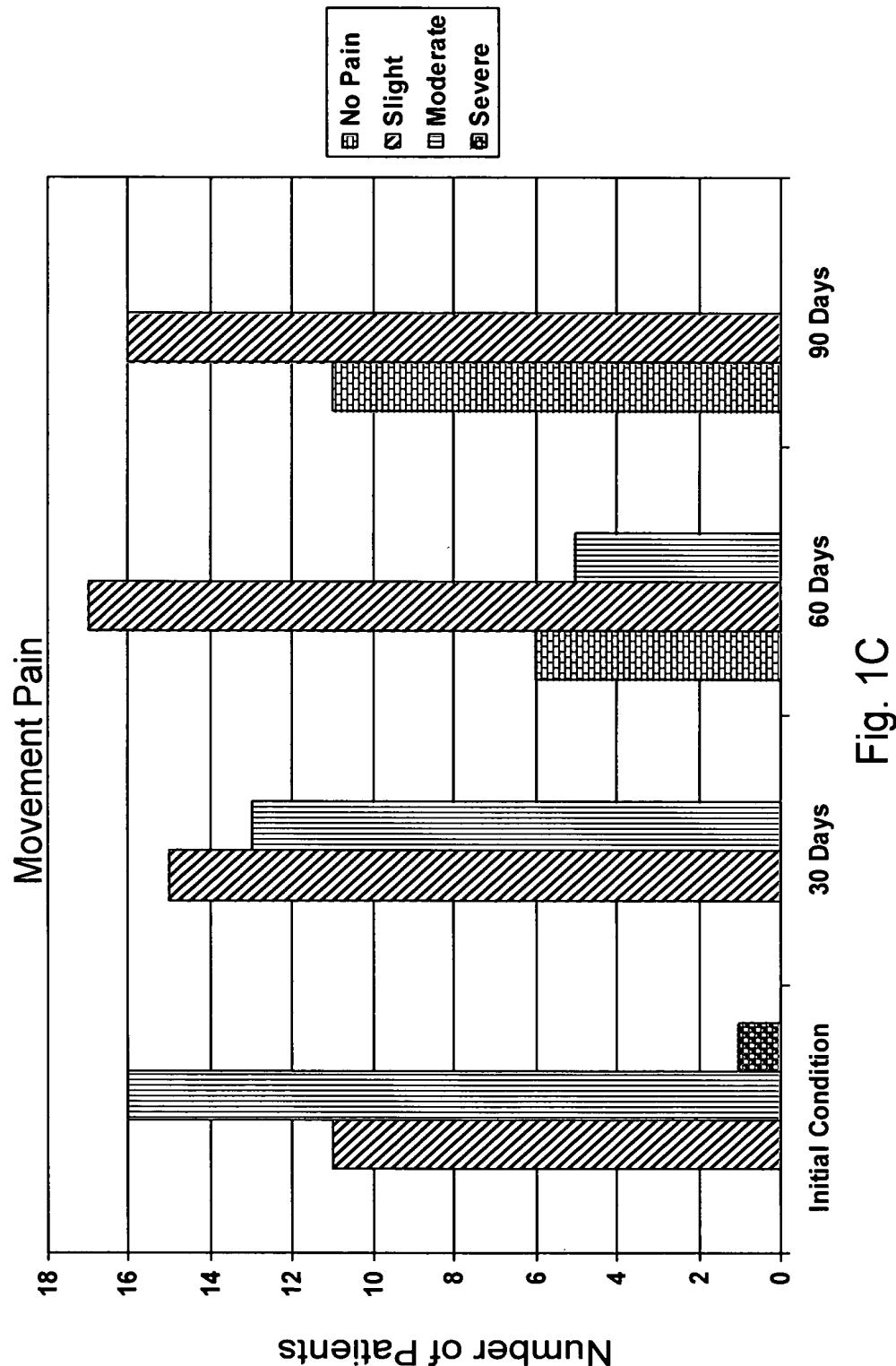

Fig. 1C

Title: Method for Treating Autoimmune Diseases  
Inventor: Hirschman  
Application No. 09/316,624  
Attorney Docket No. 11530-018-999

4/7

### Tumefaction of Soft Tissue

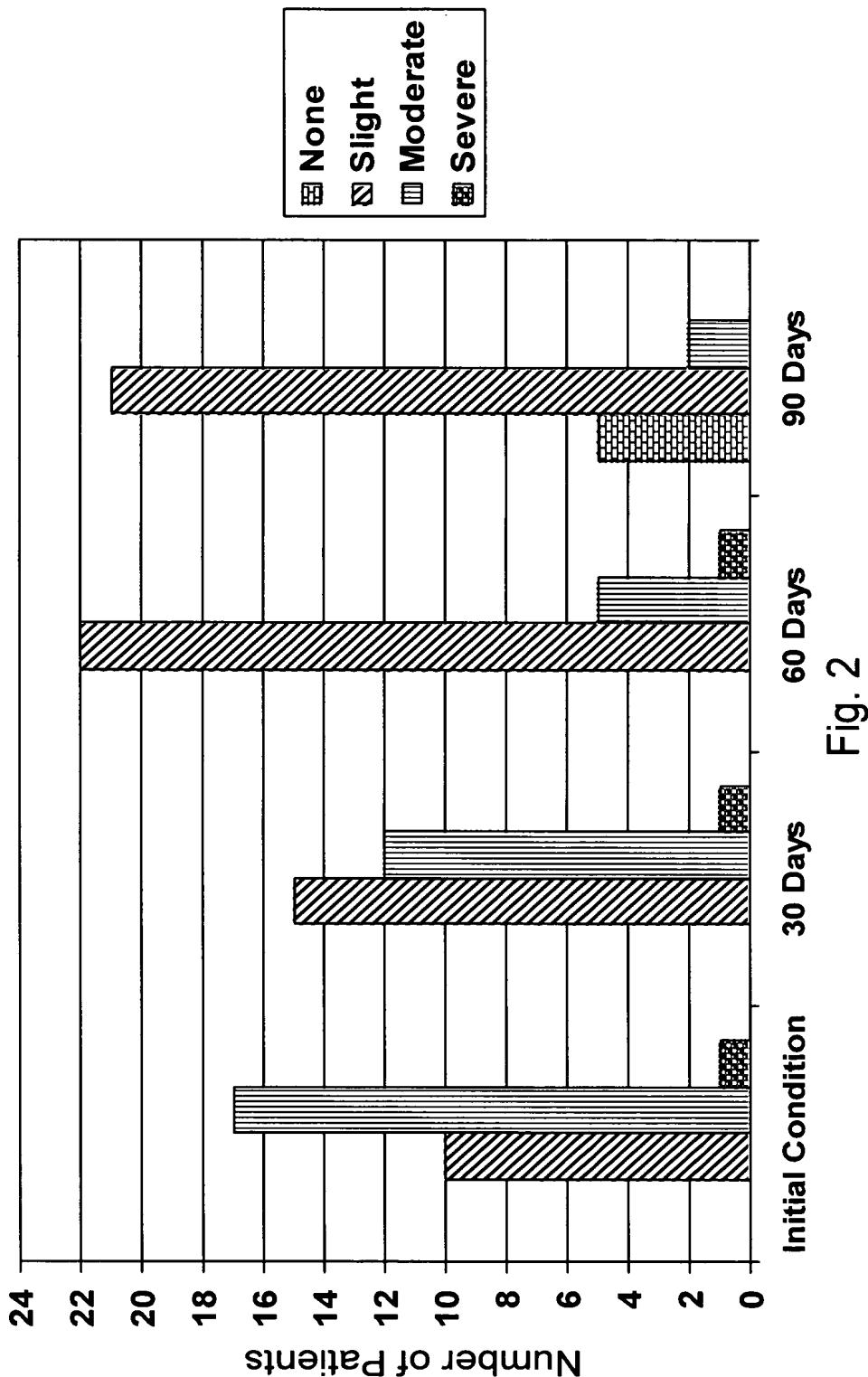

Fig. 2

Title: Method for Treating Autoimmune Diseases  
Inventor: Hirschman  
Application No. 09/316,624  
Attorney Docket No. 11530-018-999

5/7

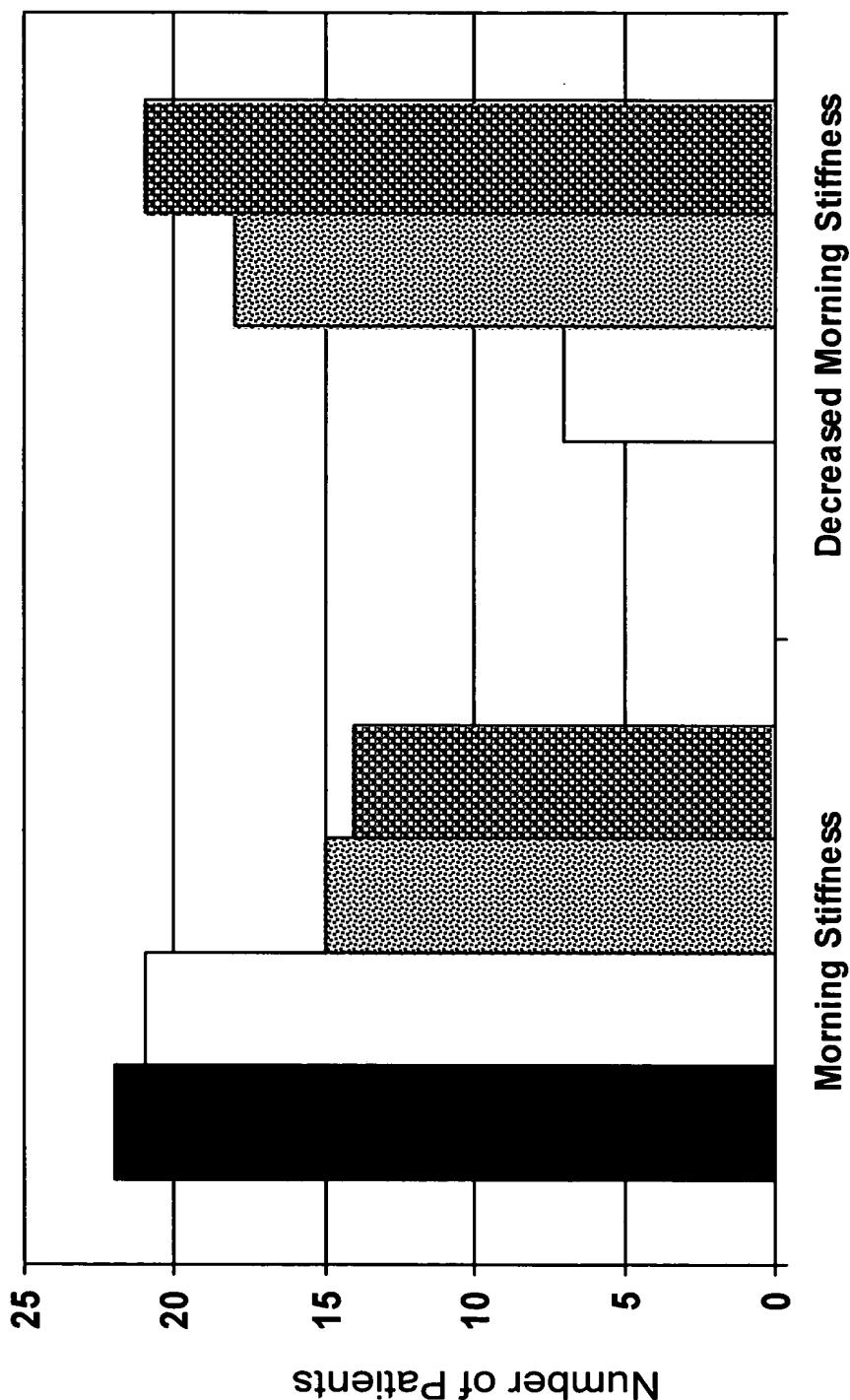

■ Pre-Treatment □ 30 Days ▨ 60 Days ▨ 90 Days

Fig. 3



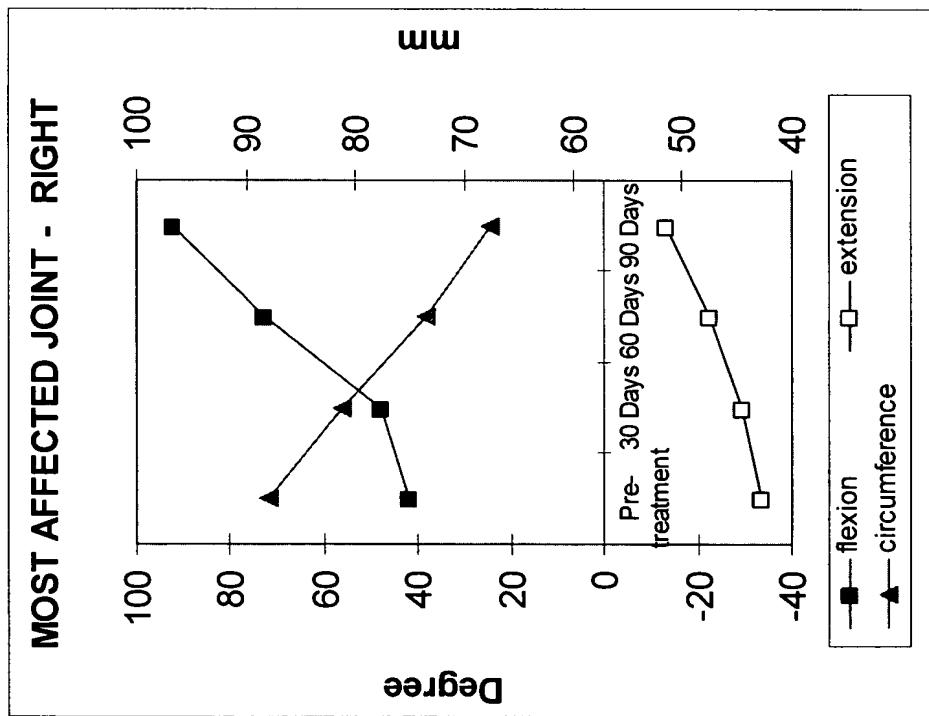

**Fig. 4A**



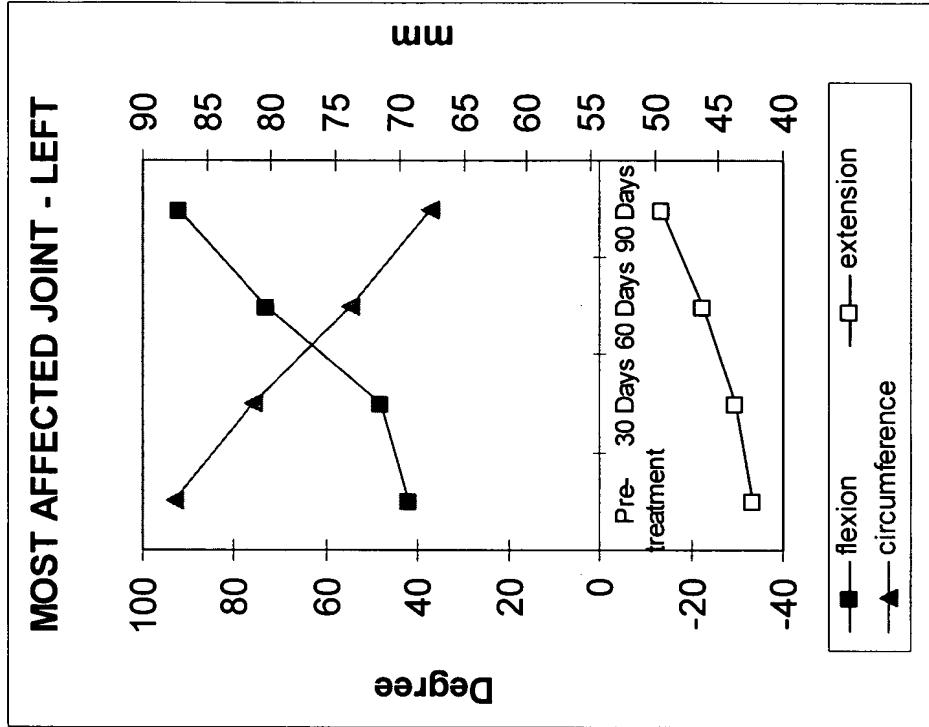

**Fig. 4B**

Title: Method for Treating Autoimmune Diseases  
Inventor: Hirschman  
Application No. 09/316,624  
Attorney Docket No. 11530-018-999

7/7

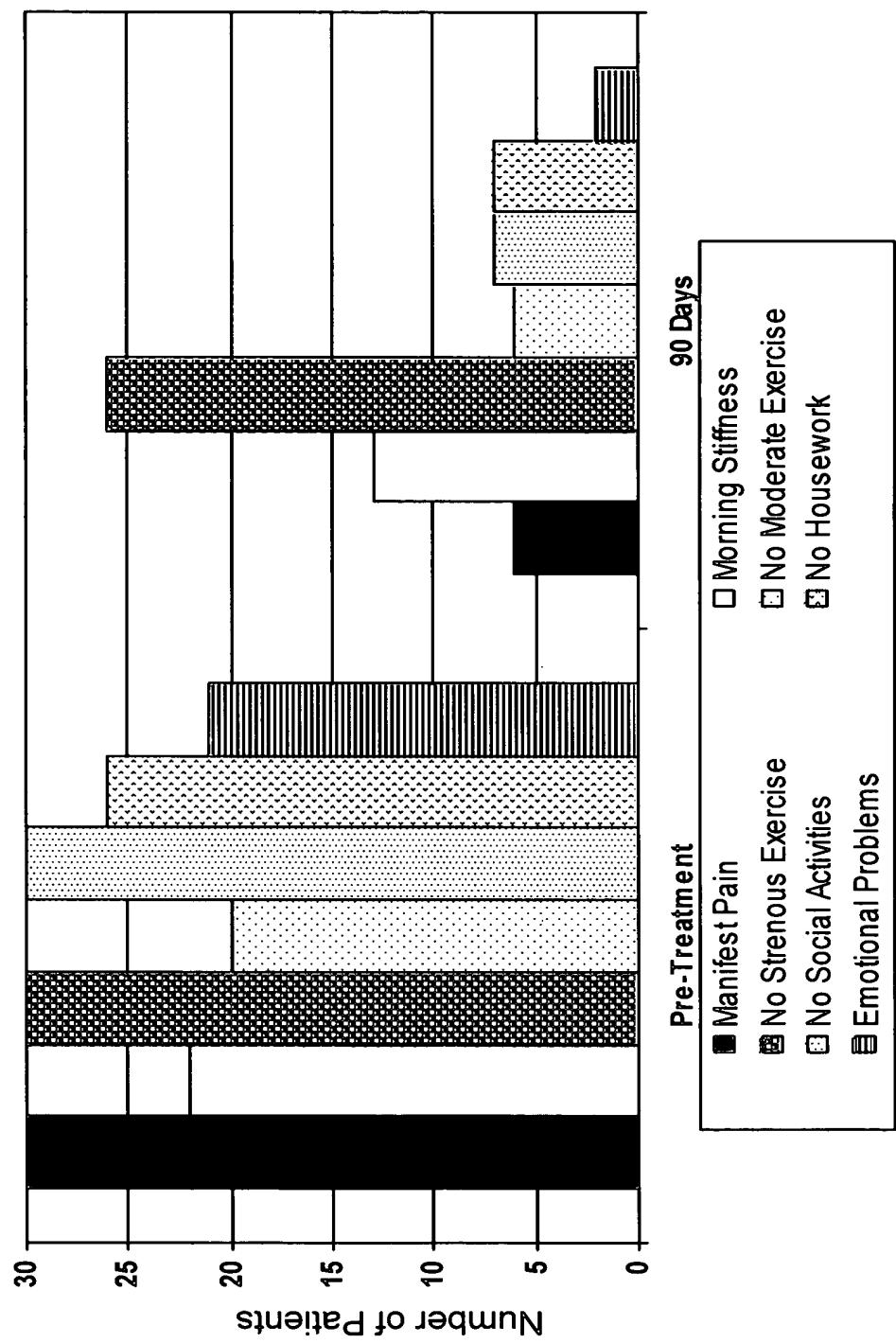

Fig. 5